Endovascular treatment of left internal thoracic artery aneurysm

Tratamento endovascular de aneurisma de artéria torácica interna esquerda

Milton Sérgio Bohatch Júnior¹ ^(D), Tércio Tanure Júnior¹, André Luiz de Oliveira¹, Maurício Serra Ribeiro¹, Edwaldo Edner Joviliano¹

Abstract

Aneurysm of the internal thoracic artery is a rare entity, with variable presentation and a potential risk of fatal rupture. Angiotomography is the diagnostic test of choice and is useful for planning treatment. Considering the morbidity of thoracic access for a direct approach and the unpredictable risk of rupture, an endovascular procedure is the treatment modality of choice for this type of aneurysm. We describe the case of an internal thoracic artery aneurysm discovered incidentally during investigation of syncope and treated by embolization with low-profile and controlled-release microcoils.

Keywords: aneurism; mammary arteries; endovascular procedures.

Resumo

O aneurisma da artéria torácica interna é uma entidade rara, com apresentação variável e risco potencial de ruptura e de morte. A angiotomografia é o exame diagnóstico de escolha, sendo útil para o planejamento terapêutico. Considerando morbidade do acesso torácico para abordagem direta e o risco imprevisível de ruptura, o procedimento endovascular se apresenta como modalidade terapêutica de escolha para tratamento desse tipo de aneurisma. Descrevemos um caso de aneurisma de artéria torácica interna, com descoberta incidental na investigação de síncope tratado com embolização com micromolas de baixo perfil e de liberação controlada.

Palavras-chave: aneurisma; artéria torácica interna; procedimentos endovasculares.

How to cite: Bohatch Júnior MS, Tanure Júnior T, Oliveira AL, Ribeiro MS, Joviliano EE. Endovascular treatment of left internal thoracic artery aneurysm. J Vasc Bras. 2020;19:e20200042. https://doi.org/10.1590/1677-5449.200042

¹Universidade de São Paulo – USP, Faculdade de Medicina de Ribeirão Preto, Hospital das Clínicas, Divisão de Cirurgia Vascular e Endovascular, Ribeirão Preto, SP, Brasil.

Financial support: None.

Conflicts of interest: No conflicts of interest declared concerning the publication of this article. Submitted: April 08, 2020. Accepted: May 18, 2020.

The study was carried out at Hospital das Clínicas, Faculdade de Medicina de Ribeirão Preto (FMRP), Universidade de São Paulo (USP), Ribeirão Preto, SP, Brazil.

INTRODUCTION

Internal thoracic artery aneurysms (ITAAs) are rare entities, generally found as pseudoaneurysms after sternotomy, endovascular procedures, or thoracic traumas.1 The first case was described in 1973 by Martin et al.² after wiring closed a sternotomy. Just 40 cases have been described over the last 40 years, two thirds of which were pseudoaneurysms.3 True aneurysms are rarer and the first case was reported in 1978 by Den Otter and Stam in a 30-year-old woman with a "coin lesion" found incidentally during a routine X-ray examination.⁴ True aneurysms have been described in association with vasculitis, connective tissue disorders, genetic syndromes, and atherosclerosis.5 Presentation of ITAAs can be variable, with findings such as anterior mediastinal mass, hemothorax, or hemoptysis, but they may also be asymptomatic and found incidentally.⁶ While ITAAs are small, rupture can be fatal and the most common initial manifestation is hemothorax with hypovolemic shock.⁷ Diagnosis is generally founded on the classic "coin lesion" finding seen on simple chest X-rays or on presence of a mass in the anterior mediastinum observed on computed tomography of the thorax.8 Angiotomography can be used to study the aneurysm in detail, which is important for planning treatment.⁶ The treatment options for pseudoaneurysms and true aneurysms are the same.4 Minimally invasive treatment using endovascular techniques with coil embolization or stenting has become the first choice option for treatment of smaller aneurysms.9 We describe a rare case of ITAA, discovered incidentally during investigation of syncope and treated with coil embolization.

CASE DESCRIPTION

The patient was a 63-year-old female, with a history of diabetes and arterial hypertension, but no prior thoracic surgery or traumas and no symptoms of intermittent claudication or cerebrovascular disease. She underwent coronary angiotomography to investigate episodes of syncope, with an incidental finding of a saccular aneurysm of the left internal thoracic artery. Her vascular physical examination did not detect any murmurs or thrills in the carotid, abdominal aorta, or femoral regions and distal pulses were present and symmetrical. Angiotomography showed a saccular aneurysm in the proximal third of the left internal thoracic artery, about 5 mm from its ostium, with a largest diameter of 9.5 mm (Figure 1), and signs of atherosclerotic disease involving the coronary arteries, with significant stenosis of the proximal third of the anterior descending artery. Although the aneurysm diameter was still less than 1 cm, the decision was

taken to treat because of the unpredictable risk of rupture in a relatively young patient.

The patient underwent endovascular treatment with access via puncture of the left brachial artery with a 6 Fr introducer, followed by superselective catheterization of the internal thoracic artery, using a 5 Fr vertebral catheter followed by a 2.7 Fr microcatheter. Angiography showed the saccular aneurysm soon after the origin of the left internal thoracic artery, with a diameter of around 1 cm and no signs of contrast leakage (Figure 2A). The ITAA was occluded using two controlled-release coils, one 10 mm x 30 cm and the other 12 mm x 30 cm, (Concerto®, Medtronic, Minneapolis, United States), extending from the distal segment to the proximal segment of the aneurysm (Figure 2B). Control arteriography showed that the subclavian artery was patent and that contrast was not filling the aneurysm sac in the internal thoracic artery. There were no transoperative complications and the patient was discharged from hospital on the first day after the operation. The patient gave her consent for this case report, including publication of the images.

DISCUSSION

The internal thoracic artery emerges from the first portion of the subclavian artery and immediately descends close to the pleura in the upper intercostal space. At the sixth intercostal space, it divides into the superior epigastric artery and the musculophrenic artery. It is responsible for supplying blood to the anterior chest wall and the breasts.^{9,10} The mean diameter of this artery is small (around 2 mm), but its flow rate can reach 150 mL/min, and it can cause severe and even fatal bleeding.^{11,12}

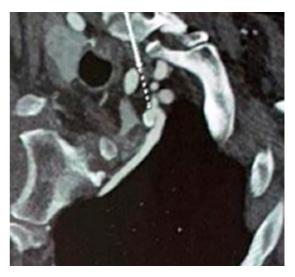

Figure 1. Angiotomography showing a saccular aneurysm of the left internal thoracic artery, with parietal calcification and without contrast leakage (white arrow).

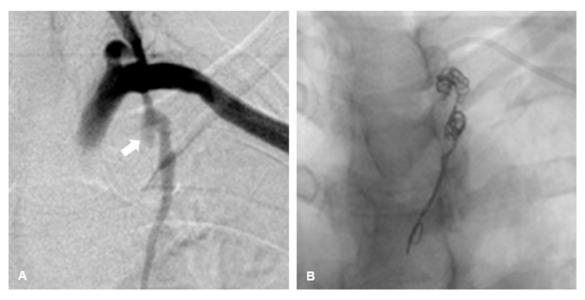

Figure 2. Angiography showing saccular aneurysm of the left internal thoracic artery without leakage of contrast. (A) Oblique view (white arrow); (B) Embolization with 10 mm x 30 cm and 12 mm x 30 cm controlled-release coils, (Concerto[®]; Medtronic[®], Minneapolis, United States).

The etiology of true aneurysms of the internal thoracic artery is generally related to vasculitis (Kawasaki disease, polyarteritis nodosa, and systemic lupus erythematosus), connective tissue diseases (Marfan Syndrome and Ehlers-Danlos Syndrome), type 1 neurofibromatosis, fibromuscular dysplasia, atherosclerosis, or idiopathic causes.^{3,7} Although endovascular treatment does not offer the possibility of definitive diagnosis by histopathology, it is presumed that the diagnosis in this case was a true atherosclerotic aneurysm, based on the patient's clinical history of hypertension and diabetes, signs of atherosclerotic disease with calcifications of coronary arteries, negative history of prior medical interventions or traumas, and no diagnosis of connective tissue diseases or vasculitis, and also on the findings of examinations. These elements lead us to assume that the aneurysm was a true aneurysm of atherosclerotic degenerative origins. Histopathological analysis of aneurysms shows that atherosclerotic degeneration is the major cause, but there are reports of degeneration of the tunica media and fibromuscular dysplasia associated with their occurrence.13

The characteristics that indicate risk with ITAAs are rapid growth and high risk of rupture.¹ It is not uncommon that they are detected as incidental findings in radiological examinations even after previous negative examinations.¹ In several cases, the only symptom presented was progressive chest pain. There are also reports of dyspnea, continuous murmur, thoracic thrill, painful parasternal edema, and even supraclavicular or intercostal masses. Around 37% of cases manifest with aneurysm rupture, causing massive hemothorax and potential risk of death.¹ The lethality of these aneurysms is because of their location within the thoracic cavity. The subatmospheric intrathoracic pressure, the dynamic movement of the chest wall, and the relative lack of adjacent supportive tissue create an ideal environment for the aneurysm to grow and for massive bleeding if it ruptures.¹¹ Additionally, expansion of the aneurysm or contained hematoma can lead to compression and paralysis of the phrenic nerve.¹¹ These are the main reasons for indicating surgical treatment of ITAAs.¹

The exact description of the size and anatomic site of the ITAA is crucial for planning surgery. Of the many different noninvasive examinations available, angiography by multislice tomography is the imaging exam of choice for diagnosis. This examination can show the aneurysm in great detail, using post-processing techniques with multiplanar formatting and volume rendering.¹¹ The aneurysm wall is generally smooth and well-defined, with the exception of mycotic aneurysms, which can have a thicker, irregular, and poorly-defined wall. Multislice tomography angiography can also show the feeder vessel and collateral vessels, which are important for planning surgery.¹⁴

True ITAAs are so rare that there is little information on management and prognosis. To date, there are no established criteria for intervention³ and the decision to treat ITAAs is based on their size, on the presence of symptoms, and on the risk of rupture.⁸ Internal thoracic artery aneurysm rupture can be fatal, since hemothorax with shock is the most common initial manifestation.³ Treatment options described in the literature are open surgical repair or endovascular treatment with stenting and/or embolization. In the case of rupture, treatment depends on the patient's hemodynamic condition.

In patients who are unstable after rupture, open surgery is still considered the method of choice.¹ Surgical exploration includes removal of the hematoma, surgical ligature of the vessel, and packing to achieve hemostasis.15 However, surgery is aggressive and it can be difficult to identify the source of bleeding, while surgical ligature can be complicated by the fragility of the vascular tissue. Miura et al.¹⁶ reported a frustrated attempt to identify the cause of bleeding in a patient with a ruptured aneurysm of the intercostal artery. Surgical repair involves other risks, such as bleeding, infection of the surgical site, injury to adjacent structures, risks related to anesthesia, slow recovery, and extended length of hospital stay.^{8,14} As a result, endovascular treatment is being adopted as an effective treatment option that is safe and less invasive, even for hemodynamically unstable patients.17

In patients who are hemodynamically stable, endovascular treatment is the first line option, because it is a minimally invasive technique widely used in the elderly, critical patients, those with coagulation disorders, and in cases with special conditions, such as patients with Marfan and Loeys-Dietz syndromes.^{11,13} Embolization with coils is the treatment of choice for arteriovenous fistulas and smaller aneurysms because the technique is relatively easy in tortuous vessels and cases with short aneurysm necks.³ There are also other agents used for embolization, such as polymers and sometimes even glues, that can be used in combination treatment with the objective of occluding the proximal and distal portions of the aneurysm to avoid it being fed by collaterals.¹¹

Exclusion of the aneurysm using covered stents is an option for certain vascular beds and some studies have shown that this is a feasible alternative treatment for ITAA.¹⁸ Alhawasli et al.¹⁹ reported successful bilateral exclusion of ITAAs employing sequential covered stents in a patient with Marfan Syndrome. Some authors believe that it is beneficial to preserve patency of the internal thoracic artery, particularly in patients with high cardiovascular risk, taking into consideration the possibility of a future need to conduct myocardial revascularization.¹

Complications related to endovascular procedures that have been identified include reflux via collaterals causing expansion of the aneurysm and recurrence of bleeding after embolization.¹¹ However, the success rate of embolized ITAAs is 94.3%.¹¹ Endovascular techniques therefore constitute a minimally invasive, safe, and effective option and are currently the treatment of choice for ITAAs.¹⁴

REFERENCES

- Piffaretti G, Carrafiello G, Franchin M, et al. Stent-graft repair of a true internal thoracic artery aneurysm. Ann Vasc Surg. 2015;29(7):1452.e11-5. http://dx.doi.org/10.1016/j.avsg.2015.04.072. PMid:26164363.
- Martin A, Ross BA, Braimbridge MV. Peristernal wiring in closure of median sternotomy. False aneurysm of the internal mammary artery. J Thorac Cardiovasc Surg. 1973;66(1):145-6. http://dx.doi. org/10.1016/S0022-5223(19)40667-3. PMid:4577107.
- Fujiyoshi T, Nishibe T, Koizumi N, Ogino H. Coil embolization of bilateral internal mammary artery aneurysms is durable in a patient with Marfan syndrome. J Vasc Surg Cases Innov Tech. 2018;4(3):216-9. http://dx.doi.org/10.1016/j.jvscit.2018.04.007. PMid:30148242.
- Khorasani H, Eiberg J, Bigaard J. Idiopathic pseudoaneurysm in a patient with breast implants. J Surg Case Rep. 2016;2016(7):1-3. http://dx.doi.org/10.1093/jscr/rjw128. PMid:27470014.
- Nevidomskyte D, Shalhub S, Aldea GS, et al. Endovascular repair of internal mammary artery aneurysms in two sisters with SMAD3 mutation. Ann Vasc Surg. 2017;41:283.e5-280. http://dx.doi. org/10.1016/j.avsg.2016.10.048. PMid:28286188.
- Almerey T, Paz-Fumagalli R, Farres H, Oldenburg WA, Hakaim AG. Idiopathic internal mammary artery aneurysm in the setting of aberrant right subclavian artery. J Vasc Surg Cases Innov Tech. 2017;3(4):251-3. http://dx.doi.org/10.1016/j.jvscit.2017.10.006. PMid:29349438.
- Okura Y, Kawasaki T, Hiura T, Seki H, Saito H. Aneurysm of the internal mammary artery with cystic medial degeneration. Intern Med. 2012;51(17):2355-9. http://dx.doi.org/10.2169/ internalmedicine.51.8139. PMid:22975548.
- Alhawasli H, Darki A, Lewis BE. Endovascular repair of bilateral internal mammary artery aneurysms in a patient with Marfan Syndrome - a case report. Int J Angiol. 2016;25(5):e39-42. PMid:28031650.
- Heyn J, Zimmermann H, Klose A, Luchting B, Hinske C, Sadeghi-Azandaryani M. Idiopathic internal mammary artery aneurysm. J Surg Case Rep. 2014;2014(12):1-3. http://dx.doi.org/10.1093/jscr/ rju125. PMid:25452261.
- Bhat D, Hufford T, Peckler S. Left internal mammary artery aneurysm presenting as a pulsatile breast mass: a case report. Breast Dis. 2016;36(4):153-5. http://dx.doi.org/10.3233/BD-160229. PMid:27589502.
- San Norberto EM, Cilleruelo A, Martin-Pedrosa M, Taylor J, Garcia-Yuste M, Vaquero C. Endovascular Treatment of posttraumatic pseudoaneurysm of the internal mammary artery. Ann Vasc Surg. 2014;28(3):743.e1-5. http://dx.doi.org/10.1016/j.avsg.2013.06.034. PMid:24556180.
- 12. Lindblom RPF, Zemgulis V, Lilieqvist A, Nyman A. Even small aneurysms can bleed: a ruptured small idiopathic aneurysm of the internal thoracic artery. Interact Cardiovasc Thorac Surg. 2013;17(3):583-5. http://dx.doi.org/10.1093/icvts/ivt248. PMid:23736660.
- 13. Datta S, Manoly I, Karangelis D, Hasan R. Pseudoaneurysm of the right internal mammary artery post vacuum-assisted closure

therapy: a rare complication and literature review. Ann Vasc Surg. 2016;31:207.e1-10. http://dx.doi.org/10.1016/j.avsg.2015.08.010. PMid:26597235.

- Wani NA, Rawa IA, Pala NA, Kosar T. Pseudoaneurysm of internal mammary artery caused by pulmonary actinomycosis. Br J Radiol. 2010;83(995):e235-8. http://dx.doi.org/10.1259/bjr/69723351. PMid:20965895.
- Kwon OY, Kim GJ, Oh TH, Lee YO, Lee SC, Cho JY. Staged management of a ruptured internal mammary artery aneurysm. Korean J Thorac Cardiovasc Surg. 2016;49(2):130-3. http://dx.doi. org/10.5090/kjtcs.2016.49.2.130. PMid:27066438.
- Miura H, Taira O, Uchida O, Usuda J, Hirai S, Kato H. Spontaneous haemothorax associated with von Recklinghausen's disease: review of occurrence in Japan. Thorax. 1997;52(6):577-8, discussion 575-6. http://dx.doi.org/10.1136/thx.52.6.577. PMid:9227730.
- Kim DW, Jeong IS, Na KJ, Oh SB, Ahn BH, Song SY. Successful treatment of a ruptured left internal mammary artery aneurysm with a delayed diagnosis of type I neurofibromatosis. J Thorac Dis. 2017;9(9):E739-42. http://dx.doi.org/10.21037/jtd.2017.08.08. PMid:29221333.
- Piffaretti G, Carrafiello G, Franchin M, et al. Stent-graft repair of a true internal thoracic artery aneurysm. Ann Vasc Surg. 2015;29(7):1452.e11-6. http://dx.doi.org/10.1016/j.avsg.2015.04.072. PMid:26164363.
- Alhawasli H, Darki A, Lewis BE. Endovascular repair of bilateral internal mammary artery aneurysms in a patient with Marfan Syndrome - a case report. Int J Angiol. 2016;25(5):e39-42. PMid:28031650.

Correspondence

Milton Sérgio Bohatch Júnior Universidade de São Paulo – USP, Faculdade de Medicina de Ribeirão Preto, Hospital das Clínicas, Divisão de Cirurgia Vascular e Endovascular R. Bernardino de Campos, 1000 - Centro CEP: 65470-000 - Ribeirão Preto (SP), Brasil Tel.: +55 (11) 3602-1000

E-mail: milton.jr87@hotmail.com

Author information

MSBJ, TTJ and ALO - Vascular surgery Residents, Hospital das Clínicas, Faculdade de Medicina de Ribeirão Preto (FMRP), Universidade de São Paulo (USP).

MSR - PhD, Professor, Divisão de Cirurgia Vascular e Endovascular, Faculdade de Medicina de Ribeirão Preto (FMRP), Universidade de São Paulo (USP).

EEJ - Tenured professor, Chief, Divisão de Cirurgia Vascular, Departamento de Cirurgia e Anatomia, Faculdade de Medicina de Ribeirão Preto (FMRP), Universidade de São Paulo (USP); Chief, Serviço de Cirurgia Vascular e Endovascular; Programa de Angiorradiologia e Cirurgia Endovascular coordinator, Hospital das Cínicas, Faculdade de Medicina de Ribeirão Preto (FMRP), Universidade de São Paulo (USP).

Author contributions

Conception and design: MSBJ Analysis and interpretation: MSBJ Data collection: MSBJ, TTJ Writing the article: MSBJ, TTJ, ALO Critical revision of the article: MSBJ, MSR, EEJ Final approval of the article*: MSBJ, TTJ, ALO, MSR, EEJ Statistical analysis: N/A. Overall responsibility: MSBJ, EEJ

*All authors have read and approved of the final version of the article submitted to J Vasc Bras.